## CONGENITAL FIBROSIS OF THE EXTRAOCULAR MUSCLES







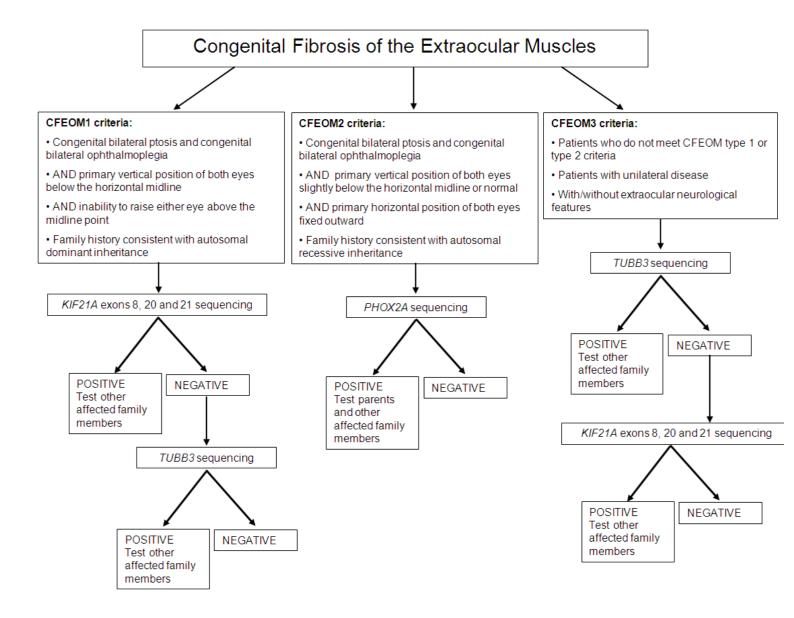

Royal Devon and Exeter NHS NHS Foundation Trust

Accredited Medical Laboratory Reference No: 2645